

Evaluation of Choroidal Thickness and Volume during the Third Trimester of Pregnancy using Enhanced Depth Imaging Optical Coherence Tomography: A Pilot Study

RENATA T ROTHWELL¹, DÁLIA M MEIRA², MARISA A OLIVEIRA³, LÍGIA F RIBEIRO⁴, SOFIA L FONSECA⁵

ABSTRACT

Background: During pregnancy the maternal choroid is exposed to the multiple haemodynamic and hormonal alterations inherent to this physiological condition. These changes may influence choroidal anatomy. In this study a quantitative assessment of overall choroidal structure is performed, by constructing a 3-dimensional topographic map of this vascular bed.

Purpose: To compare the thickness and volume of the maternal choroidal in the third trimester of pregnancy with that of an age-matched control group of women.

Materials and Methods: Twenty-four eyes of 12 pregnant women in the last trimester and 12 age-matched healthy controls (24 eyes) were included. Optical coherence tomography in enhanced depth imaging mode was used to construct maps of the choroid of the macular area. Choroidal thickness and volume were automatically calculated for the 9 subfields defined by the Early Treatment Diabetic Retinopathy Study (ETDRS). A

comparative analysis between the two groups was performed using the two-way ANOVA test.

Results: The average thickness of the choroid for the entire ETDRS area of the pregnant group was $295.15 \pm 42.40 \mu\text{m}$ and $271.56 \pm 37.65 \mu\text{m}$ in the control group ($p=0.051$). The average choroidal volume was $8.05 \pm 1.12 \text{mm}^3$ and $7.46 \pm 1.03 \text{mm}^3$, respectively ($p=0.067$). Although the choroid of the pregnant group had larger thickness and volume in all subfields compared to the control group, this difference was statistically significant only in three regions - the central subfield, minimum foveal thickness and inferior inner macula ($p<0.05$).

Conclusion: Our study suggests that in the third trimester of pregnancy the choroid may be subjected to physiological changes in structure. Whether these changes are a result of hormonal and/or haemodynamic adaptations of pregnancy remains to be studied.

Keywords: Choroid, Choroidal volume, OCT

INTRODUCTION

Pregnancy-induced physiological and pathological ocular changes are well documented in the literature. Innocuous alterations such as chloasma of the periorcular area, temporary variation in refractive error, decrease in intraocular pressure and reactive changes in retinal vessels are well described [1-3]. Pregnancy may exacerbate pre-existing conditions such as diabetic retinopathy and result in the manifestation of major late complications. A third smaller group of pregnancy-associated retinal conditions are diseases that are induced by pregnancy such as eclampsia-associated retinopathy and central serous chorioretinopathy (CSC) [1,2,4].

The choroid is a vascular region that has an important role in providing oxygen and nutrition to the outer retinal layers. This vascular network has the highest blood flow per unit weight of any tissue in the body (about 20 to 30 times greater than that of the retina), accounting for more than 70% of the blood flow in the eye [5]. Therefore, the choroid is subject to the influence of haemodynamic and possibly hormonal factors. Advances in imaging have greatly increased the ability to visualize the choroid, allowing better understanding of the choroid in health and disease. Enhanced depth imaging optical coherence tomography (EDI-OCT) is a technique, introduced by Spaide et al., that enables the visualization and measurement of the anatomical features of the choroid. This method of imaging is performed with spectral domain (SD) - OCT instruments focused on deeper ocular structures, such as the choroid [5,6].

Since the introduction of EDI-OCT the choroidal vascular response to pregnancy has been subject of few studies with discordant results [7-11]. This inconsistency might have been, at least in part, due to the fact that the choroidal thickness was measured at selected points of the macula. To our knowledge, the thickness of the macular area has not been evaluated in its entirety and choroidal macular volume has not been previously investigated in pregnancy. A quantitative assessment of overall choroidal anatomy, including volume at the posterior pole and topographic maps of this vascular bed, may be more useful in analysing choroidal behaviour [12].

The purpose of this study is to compare the thickness and volume of the maternal choroid in the third trimester of pregnancy with that of an age-matched control group of women by constructing a 3-dimensional topographic map. Considering that pregnancy is a physiological condition in which there are multiple haemodynamic and hormonal alterations that are especially pronounced in the last trimester, the authors hypothesize that pregnancy on its own may cause changes in the choroidal structure.

MATERIALS AND METHODS

The present case-control study was carried out at the Centro Hospitalar Vila Nova de Gaia/ Espinho in 2014, after approval by the hospital's Ethics Committee. Each participant was fully informed of the purpose and procedures of this study and provided written informed consent in agreement with the Declaration of Helsinki.

Twenty-four eyes of 12 healthy pregnant women and 12 healthy controls were included. The sample size was determined by the rule of thumb of 12 participants per group for pilot studies in medical research, according to vanBelle and Julious [13,14]. The pregnant women were recruited from routine medical visits of the last trimester. Inclusion criteria were an uncomplicated pregnancy in the third trimester (from 28 weeks of gestation), no systemic or ocular disease, absence of systemic medication other than prenatal vitamins, no smoking habits, emmetropia or a small refractive error (spherical equivalent $<1.5D$). The control group were healthy age-matched with a spherical equivalent inferior to 1.5D.

The participants underwent full ophthalmological examination including visual acuity, slit-lamp biomicroscopy, tonometry and fundus examination. The acquisition of the choroidal image was performed in the EDI mode of the Spectralis SD-OCT device (Heidelberg Engineering, Heidelberg, Germany) by a single experienced technician. A high resolution 19 raster line scan protocol was applied on a 20° by 20° area centred on the fovea with the horizontal lines spaced $240\mu\text{m}$ apart [Table/Fig-1].

In order to improve image quality, 100 B scans were averaged together and the Eye Tracking software of the device was used. The boundaries of the retina are automatically plotted by the OCT software. For the definition of the choroidal limits, the line of the internal limiting membrane was manually readjusted to the retinal pigment epithelium (RPE) and the line on the RPE was moved to posterior boundary of the choroid [Table/Fig-2]. Images were assessed independently by two of the co-authors, masked to the status.



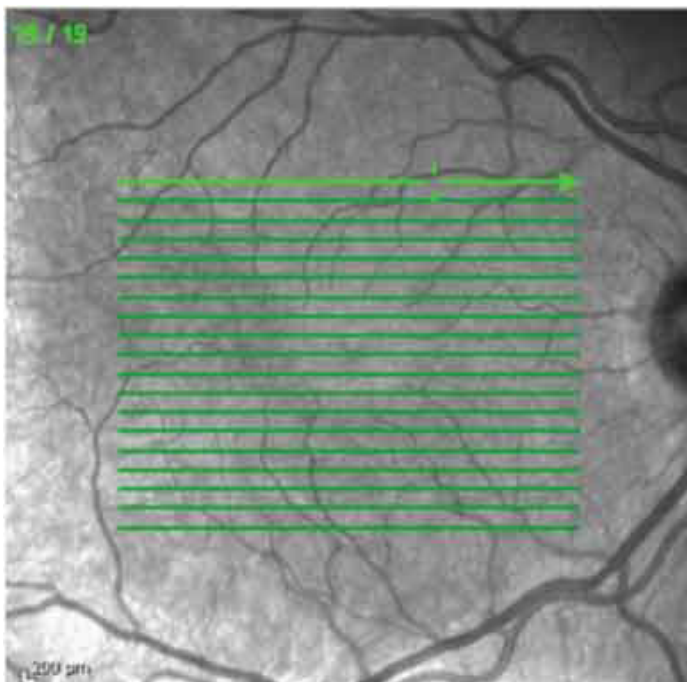

[Table/Fig-1]: The choroidal images were obtained by enhanced depth imaging optical coherence tomography (EDI-OCT) using a nineteen raster line scan protocol applied on a 20° by 20° area centred on the fovea



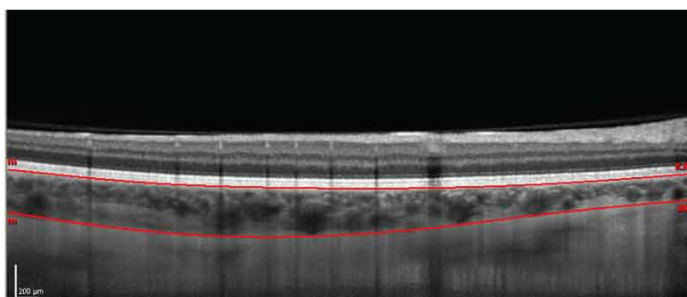

[Table/Fig-2]: EDI-OCT image demonstrating the choroidal boundaries after manual readjustment of the line of the internal limiting membrane to the retinal pigment epithelium (RPE) and the line of the RPE to the posterior limit of the choroid

Choroidal thickness and volume were calculated automatically and presented as a colour coded topographic map by the Spectralis software. The Early Treatment Diabetic Retinopathy Study (ETDRS) grid was applied to the choroidal map dividing the macula into 9 subfields, encircled by rings of 1, 3 and 6 mm in diameter: central subfield (CSF); superior inner macula (SIM), inferior inner macula (IIM), temporal inner macula (TIM), nasal inner macula (NIM) in the second ring; superior outer macula (SOM), inferior outer macula (IOM), temporal outer macula (TOM) and nasal outer macula (NOM) in the outer ring. Additionally, the minimum and maximum central choroidal thicknesses were automatically calculated [Table/Fig-3].

STATISTICAL ANALYSIS

Statistical analysis was performed on the IBM SPSS Statistics software, version 20.0. The Kolmogorov Smirnov test was used to verify the normal distribution of choroidal thickness and volume. Two-way-ANOVA data analysis was employed to test for difference in variables between the two groups. A p-value of less than 0.05 was considered to be significant.

RESULTS

The 48 eyes of 24 participants were included in our study. The mean age of the pregnant group was 32.77 ± 2.08 years, compared to 32.92 ± 3.01 years for the control group ($p=0.894$). The mean refractive error was $-0.83 \pm 0.40D$ in the group of pregnant women and $-0.52 \pm 0.47D$ in the control group ($p=0.510$). All participants had a best corrected visual acuity of 20/20 and normal ocular findings. The mean gestational age at the time of the examination was 32.4 weeks (range: 29 to 35 weeks).

There were no statistical differences in the total and subfield analysis of choroidal thickness and volume between right and left eyes, within the same patient [Table/Fig-4]. The average choroidal thickness of the ETDRS area was $295.15 \pm 42.40\mu\text{m}$ in the pregnant group and $271.56 \pm 37.65\mu\text{m}$ in the control group ($p=0.051$). The average total choroidal volume of the entire ETDRS area was $8.05 \pm 1.12\text{mm}^3$ for the pregnant group of women and $7.46 \pm 1.03\text{mm}^3$ for the control group ($p=0.067$).

In this series, choroidal thickness and volume were greater in all subfields in the pregnant women compared to the control group. This difference was statistically significant only in the CSF and volume ($p=0.034$ and 0.029 , respectively), minimum foveal thickness ($p=0.007$) and IIM thickness and volume ($p=0.017$ and 0.019 , respectively).

[Table/Fig-5] shows the difference between groups in choroidal measurements in each ETDRS subfield. The difference in thickness and volume of the whole macular area was respectively of $+23.59\mu\text{m}$ and $+0.59\text{mm}^3$. In the CSF the difference in thickness and volume was of $+32\mu\text{m}$ and $+0.02\text{mm}^3$ and in the IIM the difference was of $+29.71\mu\text{m}$ and $+0.05\text{mm}^3$ between the pregnant group of women and the control group ($p<0.05$).



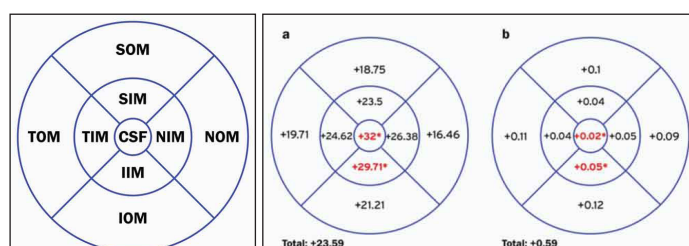

[Table/Fig-3]: Division of the macular area into the 9 ETDRS subfields: central subfield (CSF), superior inner macula (SIM), inferior inner macula (IIM), temporal inner macula (TIM), nasal inner macula (NIM), superior outer macula (SOM), inferior outer macula (IOM), temporal outer macula (TOM) and nasal outer macula (NOM)

[Table/Fig-4a,b]: Difference in choroidal (a) thickness (μm) and (b) volume (mm^3) between control subjects and the pregnant group of women in each ETDRS subfield * $p<0.05$

Subfields		Pregnant group (n=12)	Control group(n=12)	p [†]	Eye [‡]
Central subfield	Thickness	319.58±6.11	287.58±43.44	0.034*	0.718
	Min thickness	276.21±46.32	240.88±39.50	0.007*	0.719
	Max thickness	358.92±67.37	335.67±58.74	0.217	0.691
	Volume	0.25±0.04	0.23±0.04	0.029*	0.673
Superior inner macula	Thickness	318.08±66.20	294.58±44.66	0.163	0.764
	Volume	0.50±0.10	0.46±0.07	0.164	0.764
Temporal inner macula	Thickness	315.54±50.35	290.92±41.28	0.076	0.978
	Volume	0.50±0.08	0.46±0.06	0.078	0.969
Inferior inner macula	Thickness	305.29±40.88	275.58±40.60	0.017*	0.844
	Volume	0.48±0.06	0.43±0.06	0.019*	0.792
Nasal inner macula	Thickness	290.88±49.77	264.50±54.63	0.090	0.381
	Volume	0.46±0.08	0.41±0.09	0.088	0.388
Superior outer macula	Thickness	297.13±51.01	278.38±37.84	0.163	0.935
	Volume	1.58±0.67	1.48±0.20	0.161	0.948
Temporal outer macula	Thickness	288.29±47.97	268.58±34.37	0.115	0.753
	Volume	1.53±0.254	1.42±0.18	0.123	0.751
Inferior outer macula	Thickness	287.92±44.50	266.71±40.77	0.097	0.453
	Volume	1.53±0.24	1.41±0.22	0.096	0.444
Nasal outer macula	Thickness	233.67±51.72	217.21±57.07	0.306	0.326
	Volume	1.24±0.27	1.15±0.30	0.296	0.319
Total ETDRS map	Thickness	295.15±42.40	271.56±37.65	0.051	0.661
	Volume	8.05±1.12	7.46±1.03	0.067	0.643

[Table/Fig-5]: Mean Choroidal Thickness and Volume in pregnant and non-pregnant women's eyes

Values are represented as mean± standard deviation

Inner 1-3 mm from foveal centre; outer 3-6mm from foveal centre

*Comparison between pregnant and control group eyes by the two-way ANOVA test

† Comparison between right and left eyes by the two-way ANOVA test

‡ Statistical significance if p<0.05

DISCUSSION

The choroid is a vascular compartment which plays an important role in pressure regulation, temperature control and ocular nutrition [5,12,15,16]. It provides metabolic support of the RPE and blood perfusion to the outer layers of the retina and is the only source of metabolic exchange for the avascular fovea [5]. Abnormalities in choroidal structure and function are likely to contribute to the pathophysiology of many diseases affecting the retina, such as CSC or age-related macular degeneration [5,16,17].

Since the introduction of EDI-OCT technology by Spaide et al., it has been possible to accurately quantify choroidal thickness and volume in vivo [6]. However, few studies have investigated choroidal behaviour during pregnancy and to our knowledge, choroidal volume has not been documented in this subgroup.

Previous studies have measured choroidal thickness at selected points of the macula, with conflicting results. Takahashi et al., found no difference between control subjects and pregnant women at five locations (subfoveal and 3mm superior, inferior, nasal and temporal to the fovea), whilst Kara et al., and Sayin et al., showed an increased choroidal thickness at the subfoveal point [7-9]. Goktas et al., found an increased choroidal thickness at 3 points (subfoveal and 3mm nasal and temporal to the fovea) only in the second trimester of pregnancy [10].

Measurements taken at multiple single points could, however, be misleading in the global assessment of choroidal anatomy, since the irregularity of the inner choriocapillary border influences the measurement at few sampling points [12,18]. To overcome this problem, evaluation of the choroid over the entire posterior pole could be a better tool to evaluate its morphology during gestation.

In the current study, we evaluated the choroidal structure of healthy pregnant women and age-matched controls, using a volumetric analysis. The technique consists of applying manual choroidal

segmentation at each raster line, to create a 3-dimensional topographic map, which permits an overall assessment of choroidal thickness and volume at the posterior pole. This method was described by Chhablani et al., and was found to be highly reproducible ($r=0.98-0.99$) [18]. Furthermore, to minimize any residual error, the manual segmentation was performed by two masked observers and the measurements were averaged.

In our study sample, all measurements of the thickness and volume of the choroid in the macular area were greater in the pregnant group than in the control group. However, this difference was statistically significant only in the CSF (thickness $p=0.034$, volume $p=0.029$ and minimum foveal thickness $p=0.007$) and in the IIM (thickness $p=0.017$ and volume $p=0.019$).

The choroidal measurements of the controls seem to be in line with what was to be expected for the age and sex of the group, although this is not easy to assess due to the heterogeneity of populations previously described in two studies [12,18]. In line with previous studies, the macular choroid showed gradual nasal thinning in both groups: the macular choroid was thinner in the nasal subfields than in the other quadrants both in the inner and outer rings [5,17,19,20].

In pregnancy the placenta and fetal adrenal produce abundant steroids which reach the maternal circulation [1]. It has been well established that plasma cortisol concentrations are elevated during pregnancy and found at their highest levels during the third trimester, with postpartum levels returning to within the normal range [1,21]. Pregnancy is also a recognised risk factor for CSC, especially in the third trimester [2,4,21,22]. In a case-control study by Haimovici et al., an odds ratio of 7:1 was found for the risk of CSC in pregnant women compared to control subjects, after adjustment for other risk factors [23]. Corticoids may contribute to the risk of the development of CSC in pregnancy, and it is possible that the choroid in healthy pregnant women is not immune from the influence of these hormonal levels, especially during the last trimester of pregnancy.

Corticoids can influence choroidal function by altering the production of free radicals, prostaglandins and nitric oxide (NO) with the impairment of choroidal vascular autoregulation. This may lead to abnormalities in blood pressure in the choriocapillaris and result in hyperpermeability of the choroid [21,24]. The effect of the NO/cGMP cascade on the structure of the choroid has been demonstrated using EDI-OCT with systemic sildenafil producing a significant increase in choroidal perfusion and thickness in healthy young males [25]. Corticoids also increase capillary fragility and permeability and propensity to blood coagulation which may lead to choroidal hypoperfusion and venous dilation [21,22].

In a study by Imamura et al., eyes with CSC were found to have a much thickened choroid when compared to control subjects (subfoveal thickness 505µm, $p<0.001$) [26]. In CSC hyperpermeable vessels from the choriocapillaris produce increased tissue hydrostatic pressure that may result in focal RPE detachment [22,27,28]. The underlying cause of choroidal thickening in CSC is not known, but it is postulated that if the tissue hydrostatic pressure induced by hyperpermeable choroidal vessels is enough to produce damage to the RPE, then it would be expected that the choroid itself would be thickened [26,28].

A possible structural change in the choroid of healthy pregnant women may result from the physiological haemodynamic and hormonal changes that are part of the adaptation to pregnancy, which in some specific cases are associated with an increased susceptibility to CSC.

In addition to hormonal factors, cardiovascular and haematological changes may affect the choroid. Choroidal thickness has been shown to exhibit a direct significant association with ocular perfusion pressure [29]. During gestation there is a decrease in vascular resistance and in arterial blood pressure and an increase in cardiac output and in resting pulse rate. Increases in renin and angiotensin

levels produce an expansion of blood volume of up to 45% and a decrease in colloid osmotic pressure [1,2]. Since the choroid is primarily a vascular compartment, the haemodynamic changes of pregnancy may influence the choroidal shape.

Our study is limited by the small sample size. Moreover, the average gestational age of our study group was relatively early in the third trimester (average 32.4 weeks) and so our results may not reflect choroidal behaviour in the final weeks of pregnancy. Goktas et al., compared choroidal thickness in 3 selected points of the choroid of 3 groups of women during each trimester of pregnancy and found a significant increase of choroidal thickness in the second trimester of pregnancy, but not in the groups in the first or last trimesters [10]. In the future, a prospective study investigating choroidal changes during the gestational course may help better explain the effect of pregnancy on the choroidal structure. It would be interesting to determine whether the changes in choroidal thickness are more pronounced in the last weeks of pregnancy when serum cortisol reaches its highest levels.

CONCLUSION

Our results suggest that in the third trimester of pregnancy there may be an increase in thickness and volume of the maternal choroid, mainly in the central and inferior macula. Whether the physiological haemodynamic and hormonal adaptations are responsible for the choroidal structural changes in healthy pregnant women remains to be answered in future studies.

REFERENCES

- [1] Sunness JS. The pregnant woman's eye. *Surv Ophthalmol.* 1988;32:219-38.
- [2] Gouveia EB, Conceição PS, Morales MS. Ocular changes during pregnancy. *Arq Bras Oftalmol.* 2009;72:268-74.
- [3] Mackensen F, Paulus, W Max R, Ness T. Ocular changes during pregnancy. *Dtsch Arztebl Int.* 2014;111(33-34):567-76.
- [4] Errera MH, Kohly RP, da Cruz L. Pregnancy-associated retinal diseases and their management. *Surv Ophthalmol.* 2013;58:127-42.
- [5] Mrejen S, Spaide RF. Optical coherence tomography: imaging of the choroid and beyond. *Surv Ophthalmol.* 2013;58(5):387-429.
- [6] Spaide RF, Koizumi H, Pozzoni MC. Enhanced depth imaging spectral-domain optical coherence tomography. *Am J Ophthalmol.* 2008;146:496-500.
- [7] Takahashi J, Kado M, Mizumoto K, Igarashi S, Kojo T. Choroidal thickness in pregnant women measured by enhanced depth imaging optical coherence tomography. *Jpn J Ophthalmol.* 2013;57(5):435-39.
- [8] Kara N, Sayin N, Pirhan D, et al. Evaluation of subfoveal choroidal thickness in pregnant women using enhanced depth imaging optical coherence tomography. *Curr Eye Res.* 2014;39(6):642-47.
- [9] Sayin N, Kara N, Pirhan D, et al. Subfoveal choroidal thickness in preeclampsia: comparison with normal pregnant and nonpregnant women. *Semin Ophthalmol.* 2014;29:11-17.
- [10] Goktas S, Basaran A, Sakarya Y, et al. Measurement of choroid thickness in pregnant women using enhanced depth imaging optical coherence tomography. *Arq Bras Oftalmol.* 2014;77(3):148-51.
- [11] Garg A, et al. Choroidal and retinal thickening in severe preeclampsia. *Invest Ophthalmol Vis Sci.* 2014;55(9):5723-29.
- [12] Barteselli G, Chhablani J, El-Emam S, Wang H, Chuang J, Kozak I, et al. Choroidal volume variations with age, axial length, and sex in healthy subjects: a three-dimensional analysis. *Ophthalmology.* 2012;119:2572-78.
- [13] van Belle, G. Statistical rules of thumb. New York: John Wiley. 2002.
- [14] Julious, SA. Sample size of 12 per group rule of thumb for a pilot study. *Pharmaceutical Statistics.* 2005;4:287-91.
- [15] Alm A. Ocular circulation. In: Hart WM Jr, ed. *Adler's Physiology of the Eye.* 9th ed. St Louis: Mosby, 1992; pp. 198-227.
- [16] Maul EA, Friedman DS, Chang DS, Boland MV, Ramulu PY, Jampel HD, et al. Choroidal thickness measured by spectral domain optical coherence tomography: factors affecting thickness in glaucoma patients. *Ophthalmology.* 2011;118:1571-79.
- [17] Noori J, Riazi Esfahani M, Hajizadeh F, Zaferani MM. Choroidal mapping; a novel approach for evaluating choroidal thickness and volume. *J Ophthalmic Vis Res.* 2012;7:180-85.
- [18] Chhablani J, Barteselli G, Wang H, El, et al. Repeatability and reproducibility of manual choroidal volume measurements using enhanced depth imaging optical coherence tomography. *Invest Ophthalmol Vis Sci.* 2012;53(4):2274-80.
- [19] Margolis R, Spaide RF. A pilot study of enhanced depth imaging optical coherence tomography of the choroid in normal eyes. *Am J Ophthalmol.* 2009;147:811-15.
- [20] Shin JW, Shin YU, Lee BR. Choroidal thickness and volume mapping by a six radial scan protocol on spectral-domain optical coherence tomography. *Ophthalmology.* 2012;119:1017-23.
- [21] Bouzas EA, Karadimas P, Pournaras CJ. Central serous chorioretinopathy and glucocorticoids. *Surv Ophthalmol.* 2002;47:431-48.
- [22] Nicholson B, Noble J, Forooghian F, Meyerle C. Central serous chorioretinopathy: update on pathophysiology and treatment. *Surv Ophthalmol.* 2013;58:103-26.
- [23] Haimovici R, Koh S, Gagnon DR, Leherfeld T, Welik S. Risk factors for central serous chorioretinopathy: a case-control study. *Ophthalmology.* 2004;111:244-49.
- [24] Tittl MK, Spaide RF, Wong D, Pilotto E, Yannuzzi LA, Fisher YL, et al. Systemic findings associated with central serous chorioretinopathy. *Am J Ophthalmol.* 1999;128:63-68.
- [25] Kim DY, Silverman RH, Chan RV, Khanifar AA, Rondeau M, Lloyd H, et al. Measurement of choroidal perfusion and thickness following systemic sildenafil (Viagra®). *Acta Ophthalmol.* 2013;91:183-88.
- [26] Imamura Y, Fujiwara T, Margolis R, Spaide RF. Enhanced depth imaging optical coherence tomography of the choroid in central serous chorioretinopathy. *Retina.* 2009;29:1469-73.
- [27] Maruko I, Iida T, Sugano Y, Ojima A, Ogasawara M, Spaide RF. Subfoveal choroidal thickness after treatment of central serous chorioretinopathy. *Ophthalmology.* 2010;117(9):1792-99.
- [28] Jirarattanasopa P, Ooto S, Tsujikawa A, Yamashiro K, Hangai M, Hirata M, et al. Assessment of macular choroidal thickness by optical coherence tomography and angiographic changes in central serous chorioretinopathy. *Ophthalmology.* 2012;119:1666-78.
- [29] Kim M, Kim SS, Kwon HJ, Koh HJ, Lee SC. Association between choroidal thickness and ocular perfusion pressure in young, healthy subjects: enhanced depth imaging optical coherence tomography study. *Invest Ophthalmol Vis Sci.* 2012;53(12):7710-17.

PARTICULARS OF CONTRIBUTORS:

1. Department of Ophthalmology, Centro Hospitalar Vila Nova de Gaia/Espinho, Portugal.
2. Department of Ophthalmology, Centro Hospitalar Vila Nova de Gaia/Espinho, Portugal.
3. Department of Ophthalmology, Centro Hospitalar Vila Nova de Gaia/Espinho, Portugal.
4. Department of Ophthalmology, Centro Hospitalar Vila Nova de Gaia/Espinho, Portugal.
5. Department of Ophthalmology, Centro Hospitalar Vila Nova de Gaia/Espinho, Portugal.

NAME, ADDRESS, E-MAIL ID OF THE CORRESPONDING AUTHOR:

Dr. Renata T. Rothwell,
Serviço de Oftalmologia do Centro Hospitalar Vila Nova de Gaia/Espinho,
Rua Conceição Fernandes-4434-502 Vila Nova de Gaia, Portugal.
E-mail : renata@tamegao.com

FINANCIAL OR OTHER COMPETING INTERESTS: None.

Date of Submission: **Feb 01, 2015**
Date of Peer Review: **Apr 17, 2015**
Date of Acceptance: **May 14, 2015**
Date of Publishing: **Aug 01, 2015**